

C1

C2

C3

BEST AVAILABLE COPY

WRI ST IESION
BASAL CELL
AFR AGE 85



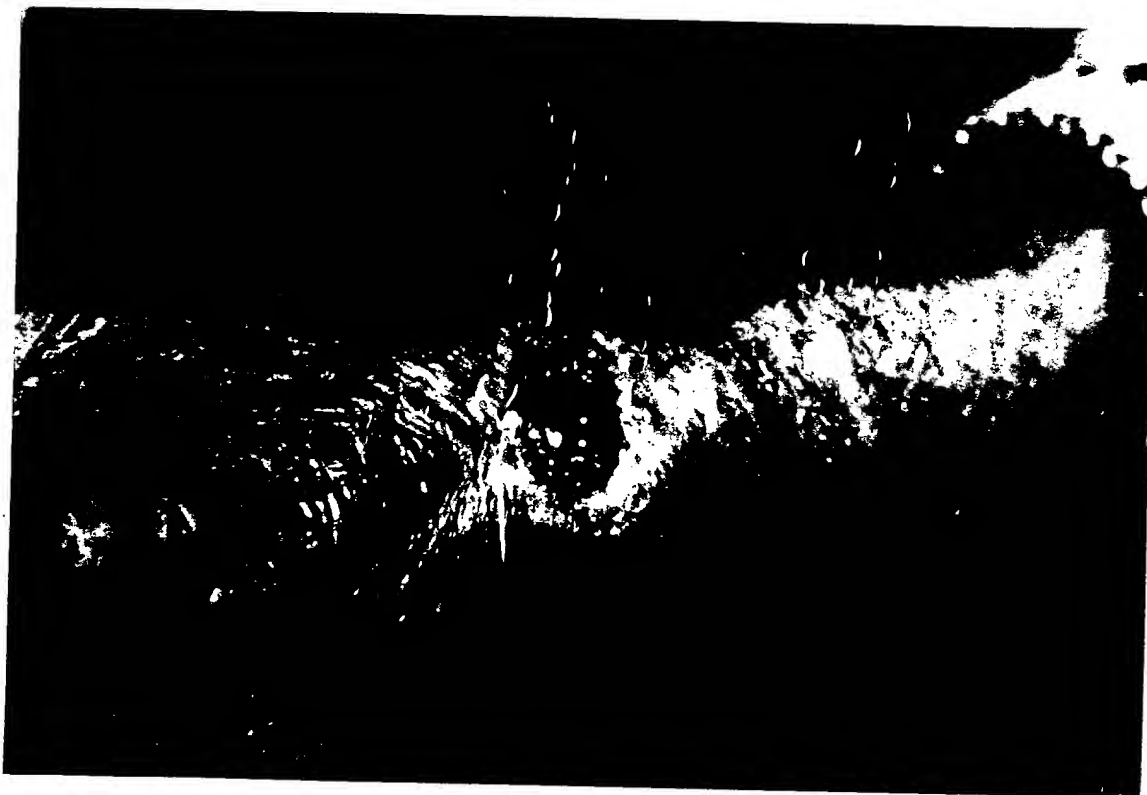

C4



C5

BEST AVAILABLE COPY